



**Dr Charles Daniels**  
BDS MScD PhD, FDSRCS (Eng)  
MOrthRCS(Edin) FDSOrthRCS(Eng)  
**Specialist Orthodontist**

## Orthodontic treatment cases W1a

**Age** Adolescent **Problems** Missing Lower left second premolar and retained primary tooth 75 . Deep overbite. Mild crowding.

**Treatment** : The case was aligned (and the primary tooth retained) using fixed appliances to both arches and completed treatment in 19 months.

Fixed retainers were placed to maintain the alignment.



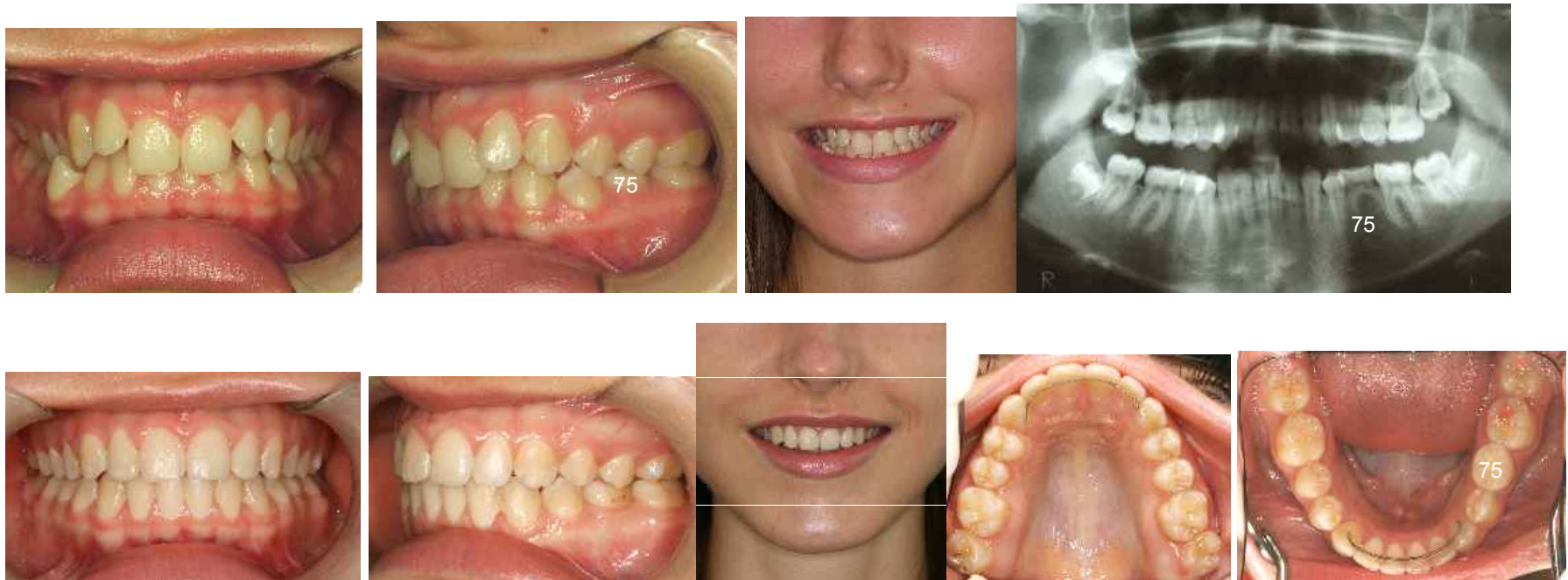

The commercial use of this material is strictly prohibited. Educational use is by permission only © North Sydney Orthodontics 2008