



Dr Charles Daniels
BDS MScD PhD, FDSRCS (Eng)
MOrthRCS(Edin) FDSOrthRCS(Eng)
Specialist Orthodontist

Orthodontic treatment cases

Space opening : This patient has a missing upper second incisor. The space has been opened for a tooth replacement. The final picture demonstrates the potential problems if the tooth replacement is less than ideal with poor colour match and symmetry.



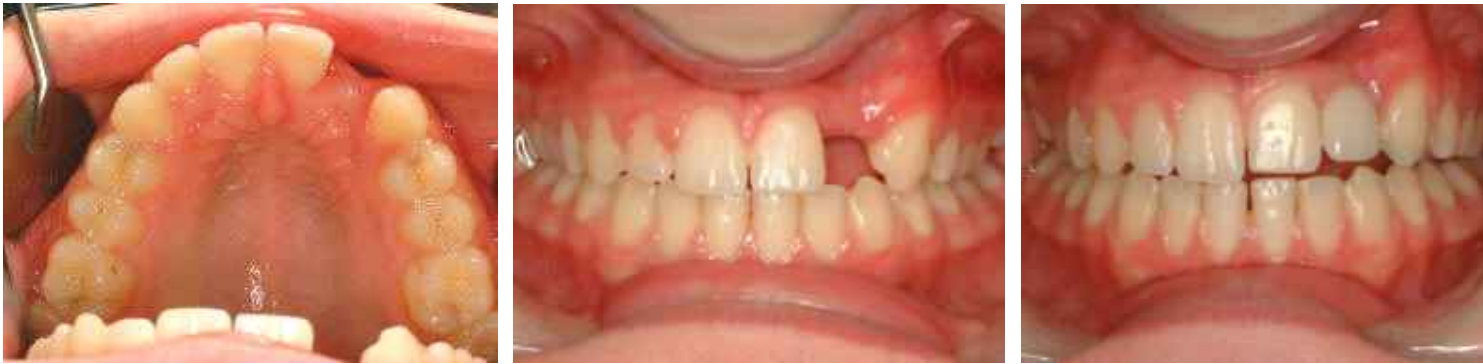

The commercial use of this material is strictly prohibited. Educational use is by permission only © North Sydney Orthodontics 2008