



**Dr Charles Daniels**  
BDS MScD PhD, FDSRCS (Eng)  
MOrthRCS(Edin) FDSOrthRCS(Eng)  
**Specialist Orthodontist**

## Orthodontic treatment cases

**Age Adolescent Problems** irregular teeth, overcrowding, transposition of tooth 22 and 23.

**Treatment** Extract 23 and 3 premolars were extracted, upper and lower fixed appliances and the treatment completed in 18 months.



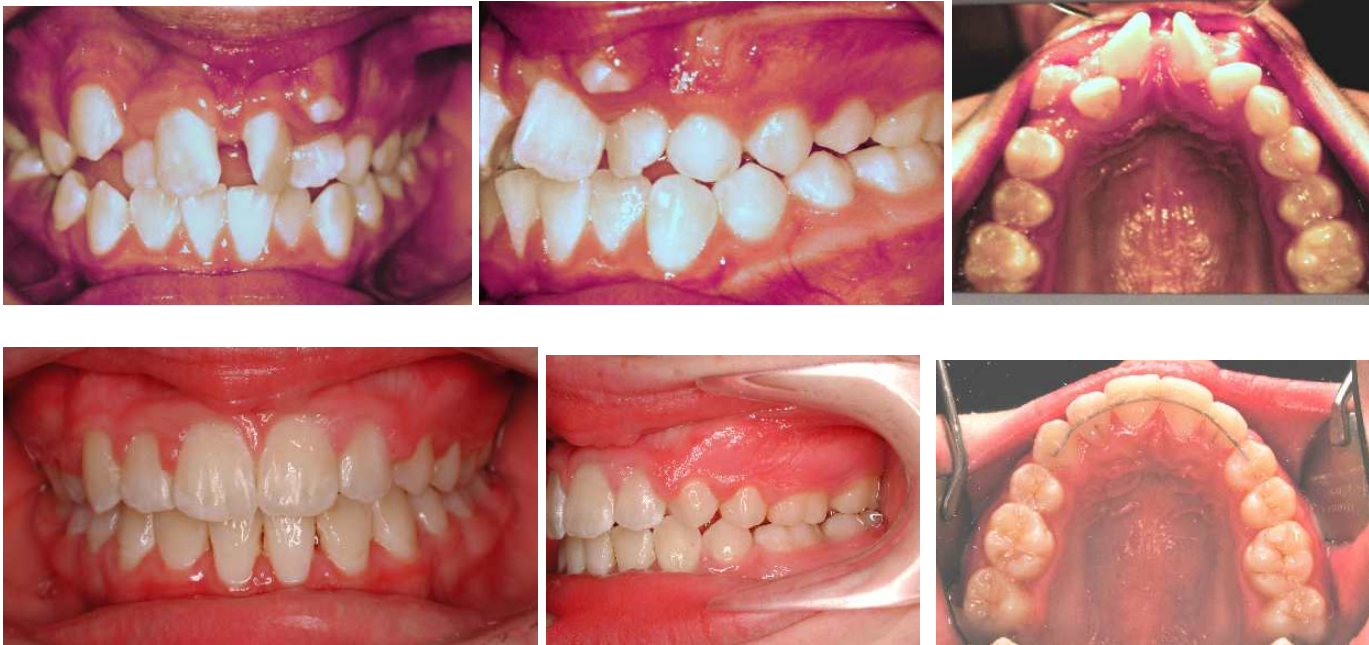

The commercial use of this material is strictly prohibited. Educational use is by permission only © North Sydney Orthodontics 2008