



Dr Charles Daniels
BDS MScD PhD, FDSRCS (Eng)
MOrthRCS(Edin) FDSOrthRCS(Eng)
Specialist Orthodontist

Orthodontic treatment cases

Age young child. **Problem** An extra tooth is present that is blocking the eruption of the upper right central incisor. **Treatment** : The supernumerary tooth and deciduous teeth were removed and a attachment / gold chain was placed on the buried incisor. A simple upper fixed appliance applied traction to deliver the incisor into position in 20 months.

Initial



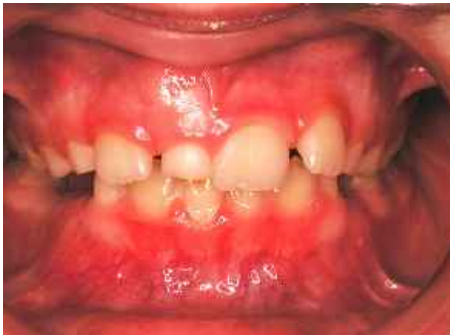

Treatment



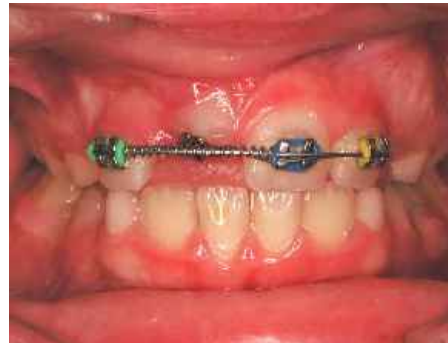

Interim result



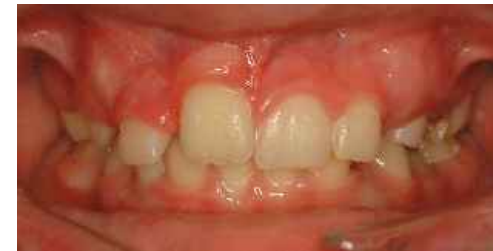

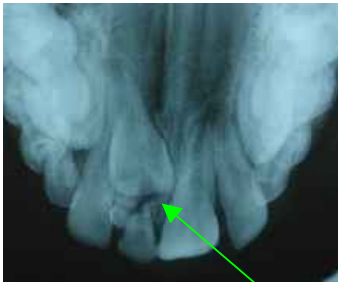

Extra tooth