



Dr Charles Daniels
BDS MScD PhD, FDSRCS (Eng)
MOrthRCS(Edin) FDSOrthRCS(Eng)
Specialist Orthodontist

Orthodontic treatment cases

Age young child. **Problem** An extra tooth is present that is blocking the eruption of the upper left central incisor. **Treatment** : The supernumerary tooth and deciduous teeth were removed and a attachment / gold chain was placed on the buried incisor. The treatment was complicated by the lack of teeth to provide anchorage and the horizontal position of the central incisor. Interim result obtained in 20 months.



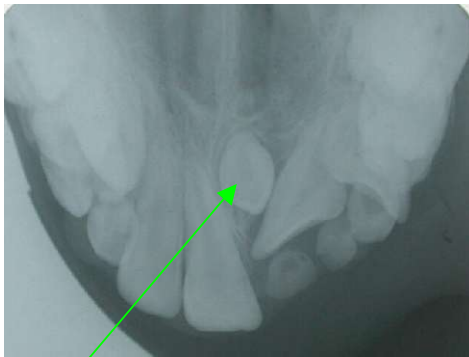

Extra tooth



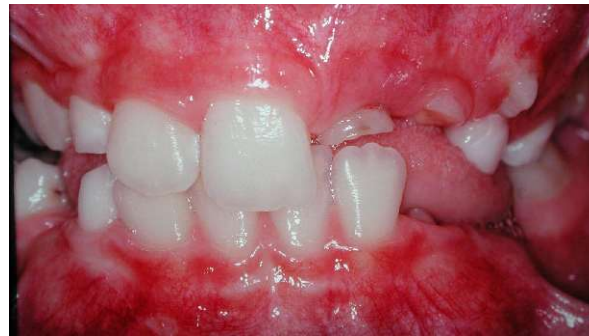

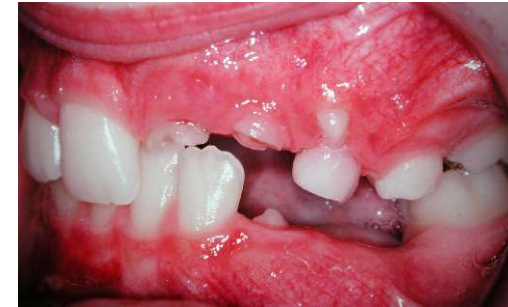

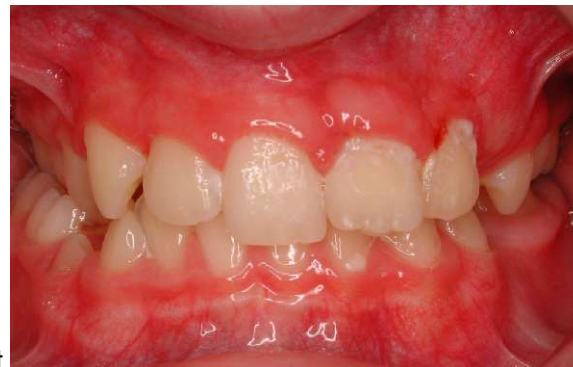

Interim result

